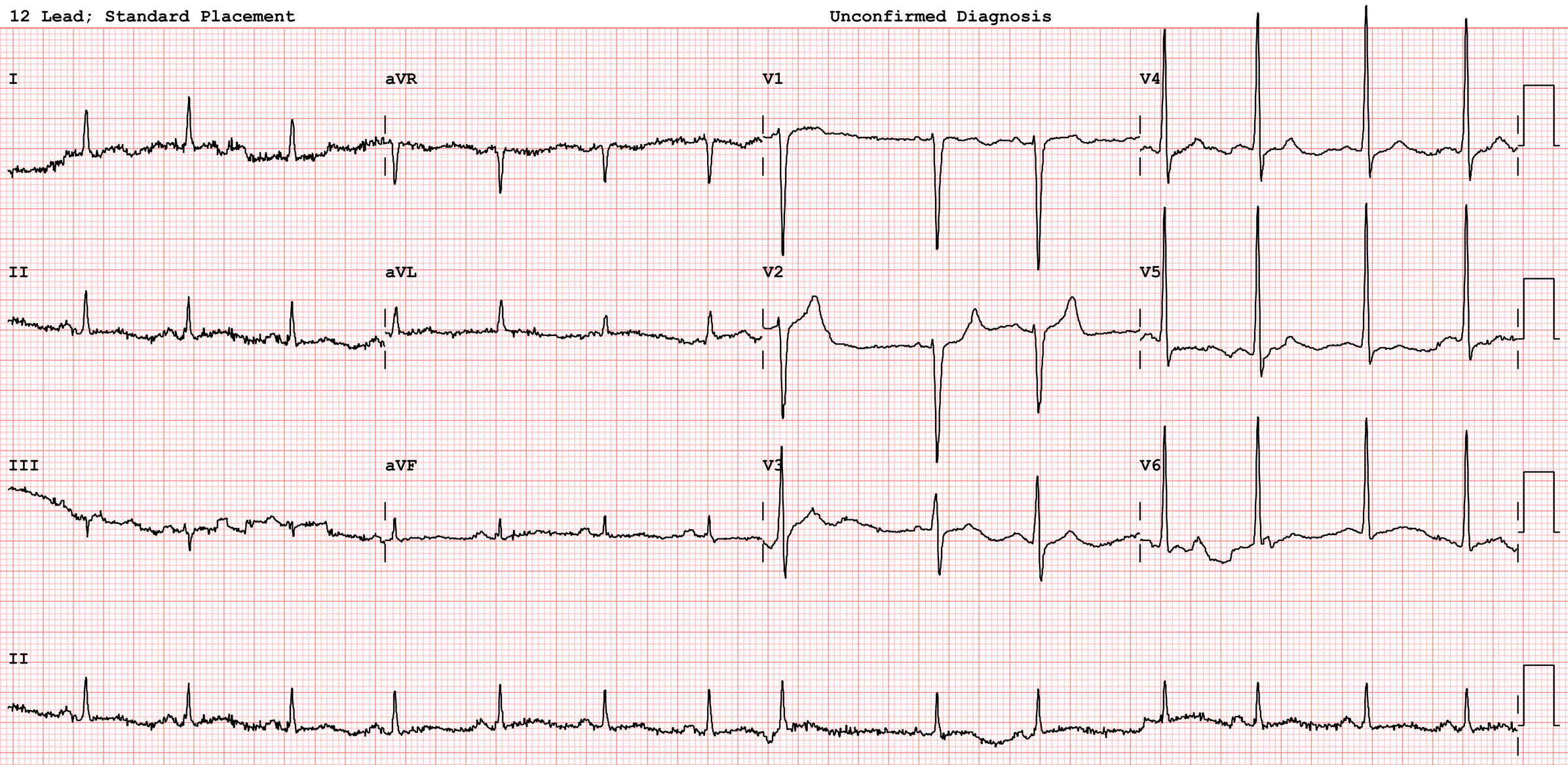
SATYANARAYANA REDDY 04/07/2024 18:35:03

74 Years Male SRINIVASA HEART CENTRE,HNK,WGL.

Rate	88	. SINUS RHYTHM.....normal P axis, V-rate 50- 99
RR	682	. ATRIAL PREMATURE COMPLEX.....SV complex w/ short R-R interval
PR	145	. CONSIDER LEFT VENTRICULAR HYPERTROPHY.....(S V1/V2+R V5/V6) >3.50mV
QRSD	93	. BORDERLINE T ABNORMALITIES, LATERAL LEADS.....T flat/neg, I aVL V5 V6
QT	387	. BASELINE WANDER IN LEAD(S) V6
QTcB	469	
QTcF	440	
--AXIS--		
P	69	
QRS	22	
T	48	

- ABNORMAL ECG -

12 Lead; Standard Placement Unconfirmed Diagnosis



Device: Speed: 25 mm/sec Limb: 10 mm/mV Chest: 10.0 mm/mV F 60~ 0.15-150 Hz 100B CL P?